



ASSOCIATION DE RYTHMOLOGIE
INTERVENTIONNELLE & STIMULATION

BIOSENSE – COHERENT vs HD COLORING

Dr Rosier et Dr Durand

Infirmierie Protestante – Juin 2020

HISTORIQUE PATIENT

- Homme de 83 ans en flutter atypique
- Antécédant d'ablation de FA :
 - isolation veines pulmonaires
 - lignes toit et isthme mitral

MATERIEL BWI

- Ablation : STSF noire
- Sinus : DECANAV orange
- Mapping : PENTARAY orange

ECG DEBUT



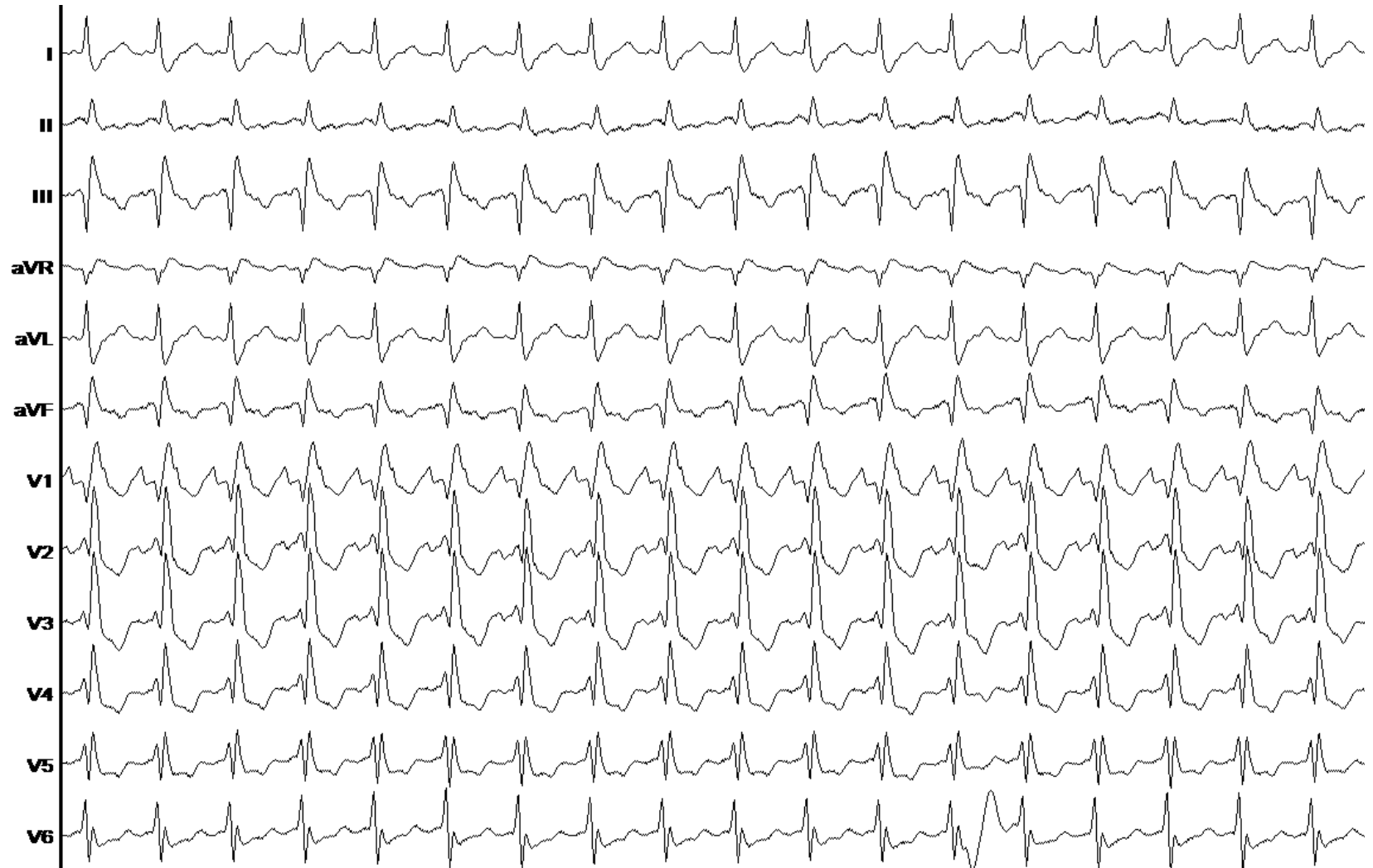

Carte COHERENT vs HDC

(cycle 260ms)

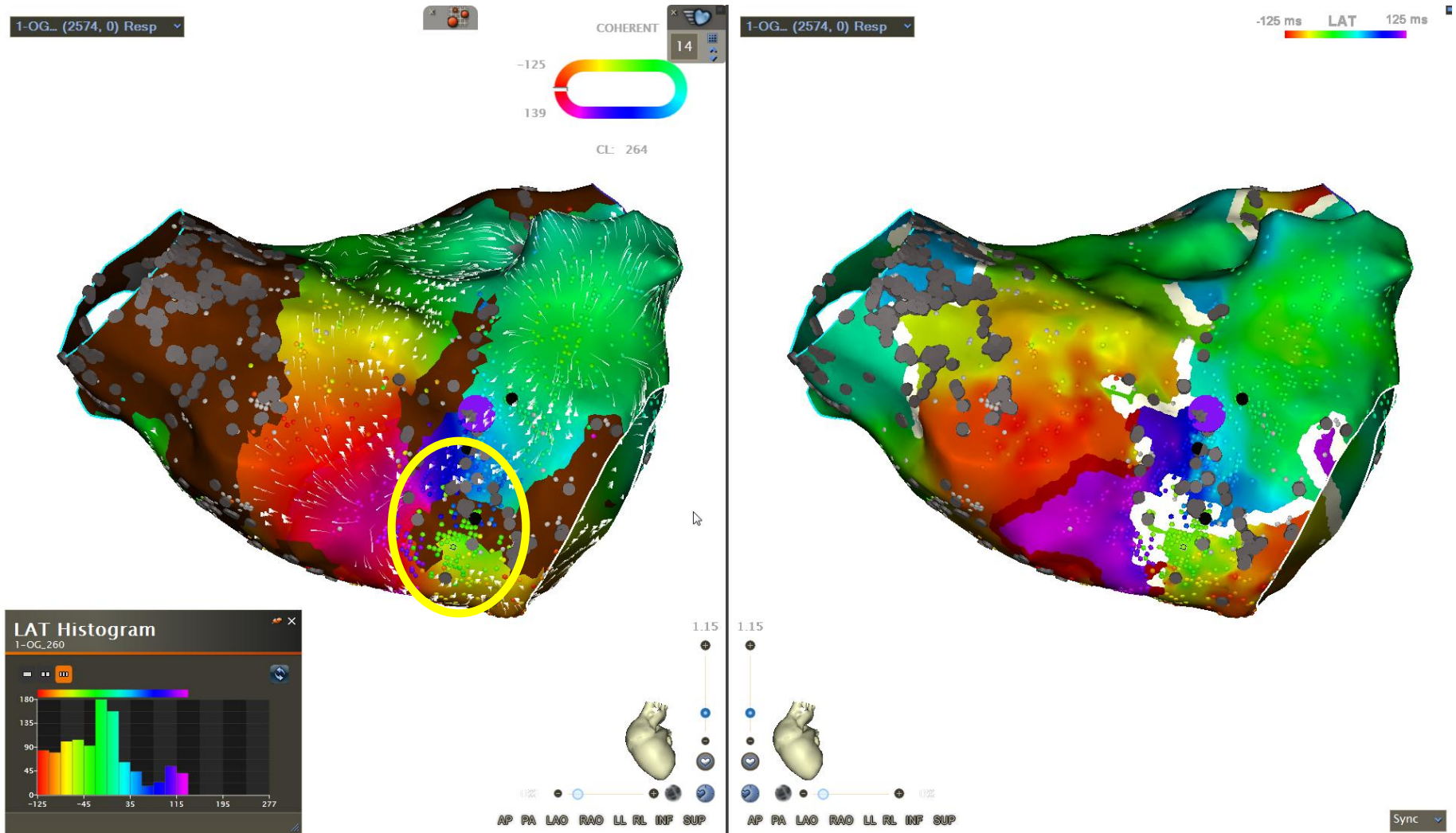

Carte COHERENT vs HDC

(cycle 260 mS)



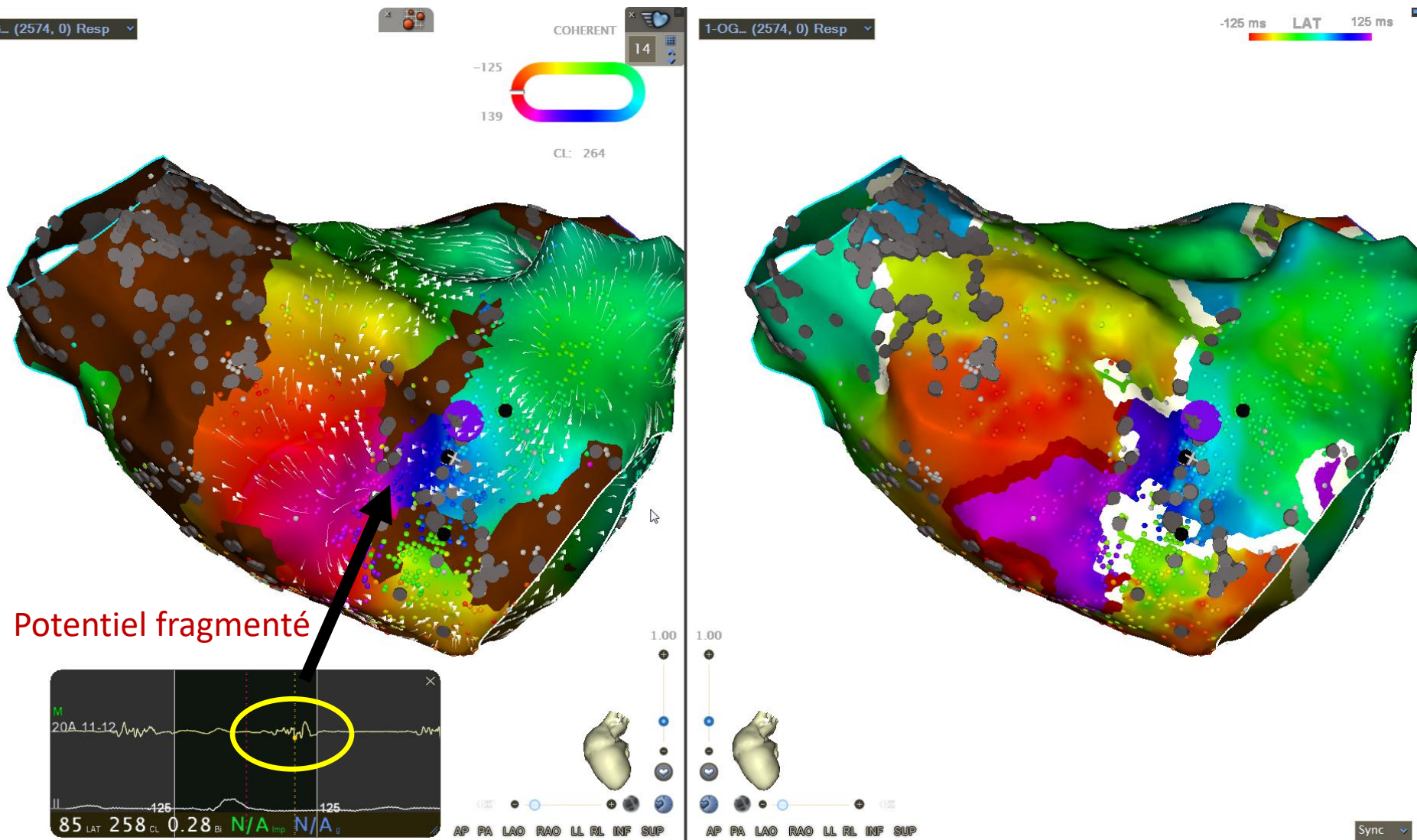

Carte COHERENT vs VOLTAGE



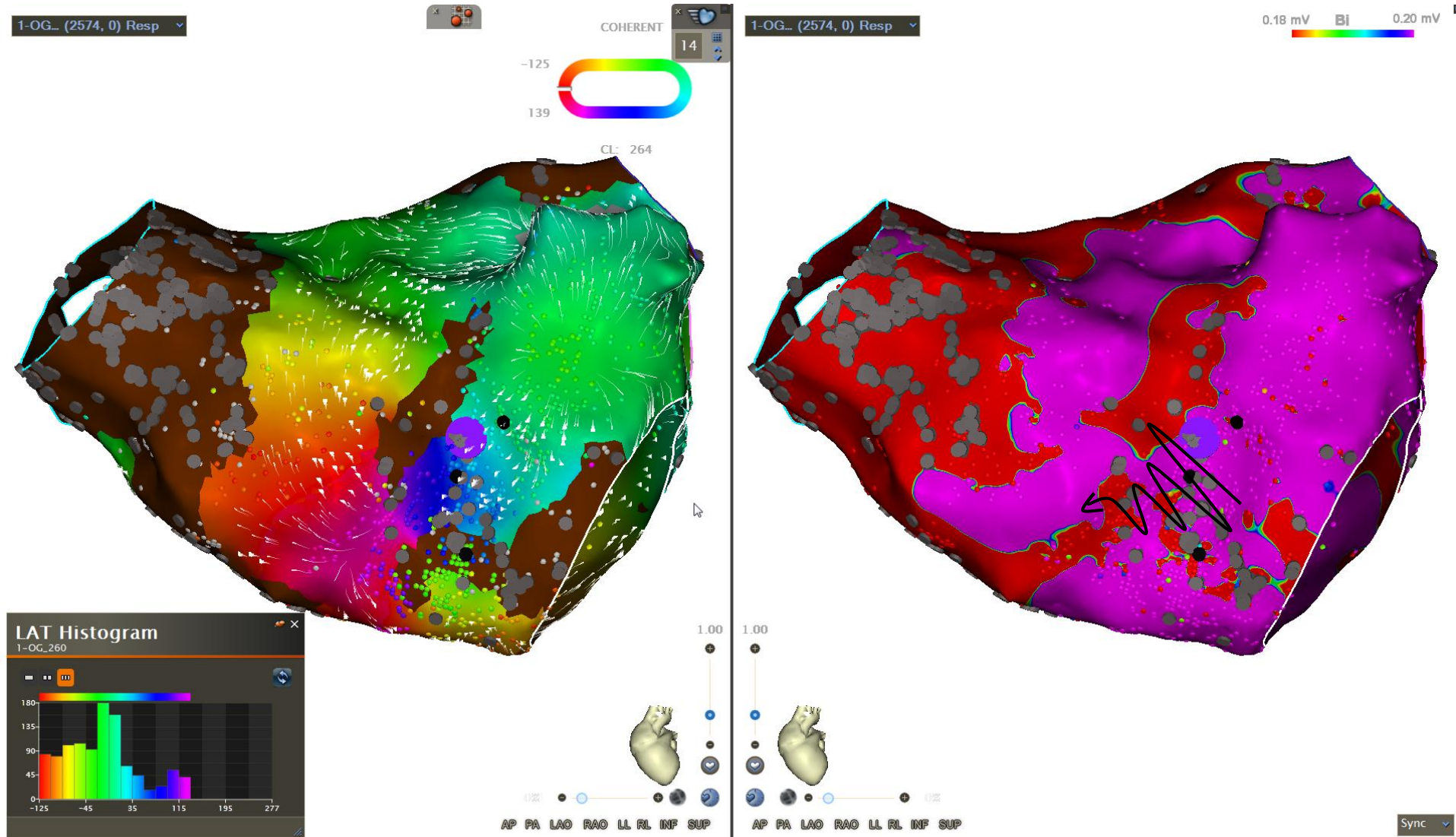

RETOUR SINUSAL signaux IC



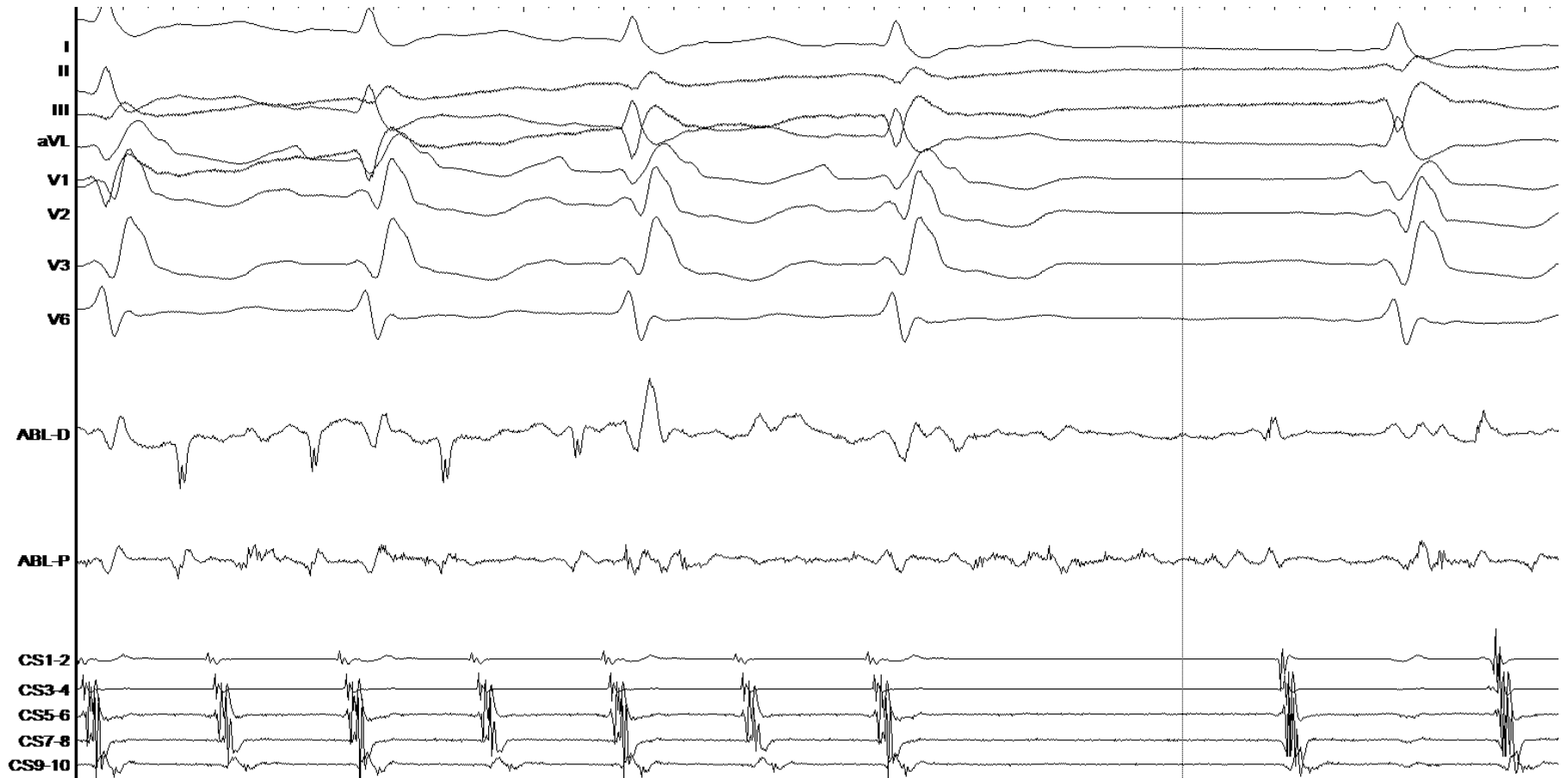

RETOUR SINUSAL 12D



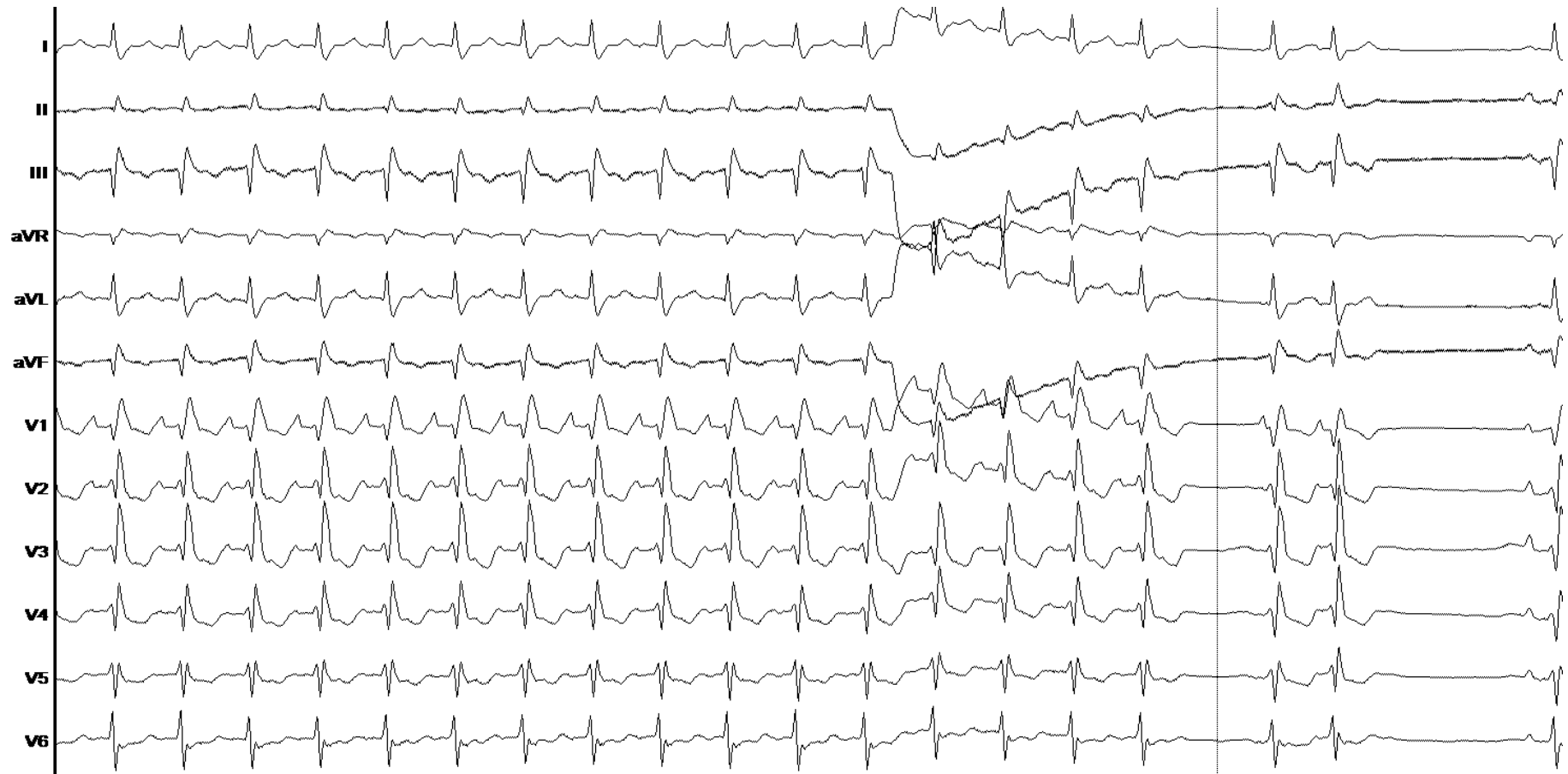

Ligne antérieure



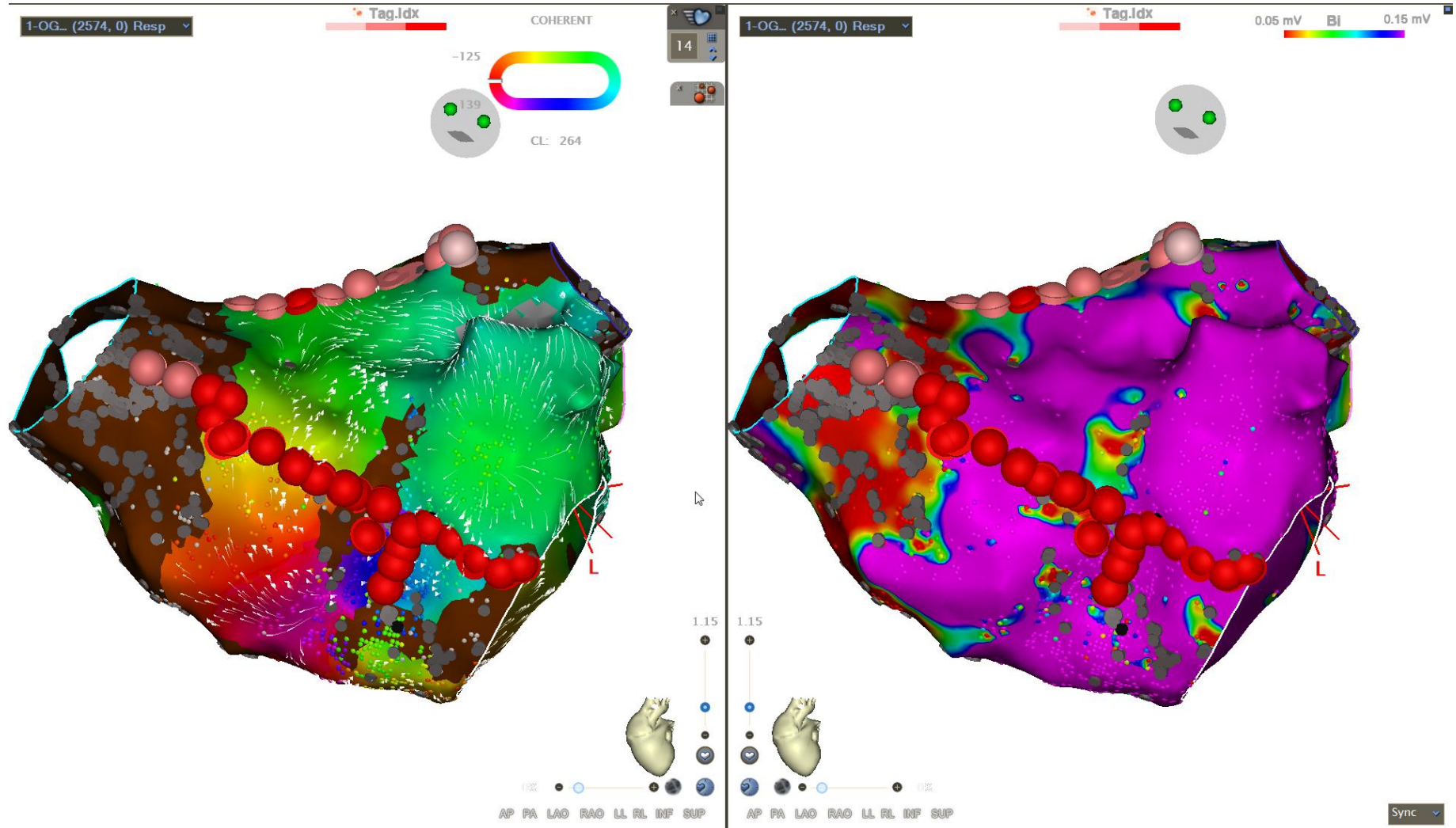

Ligne du toit



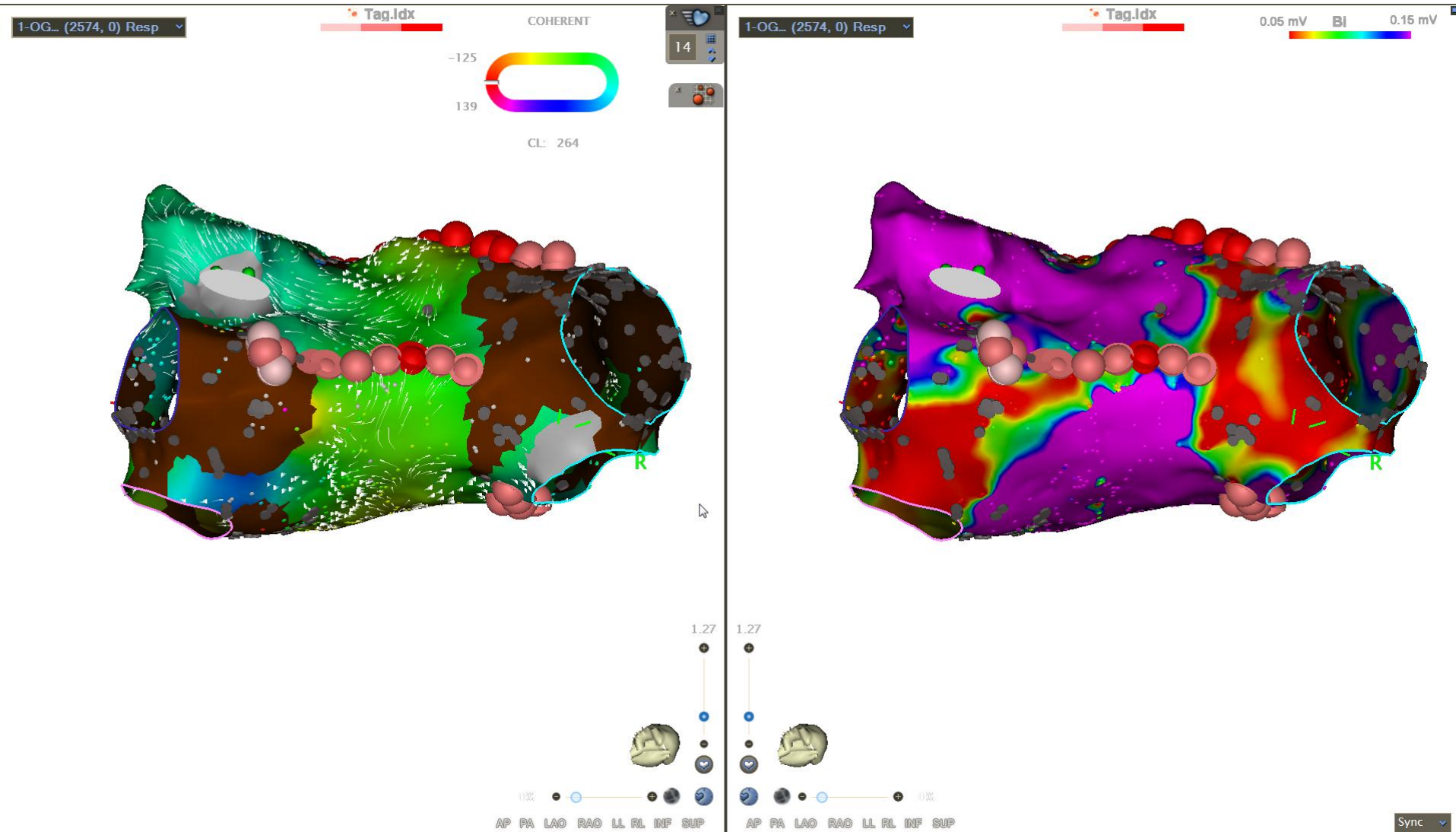

Vérification blocs lignes toit et antérieure



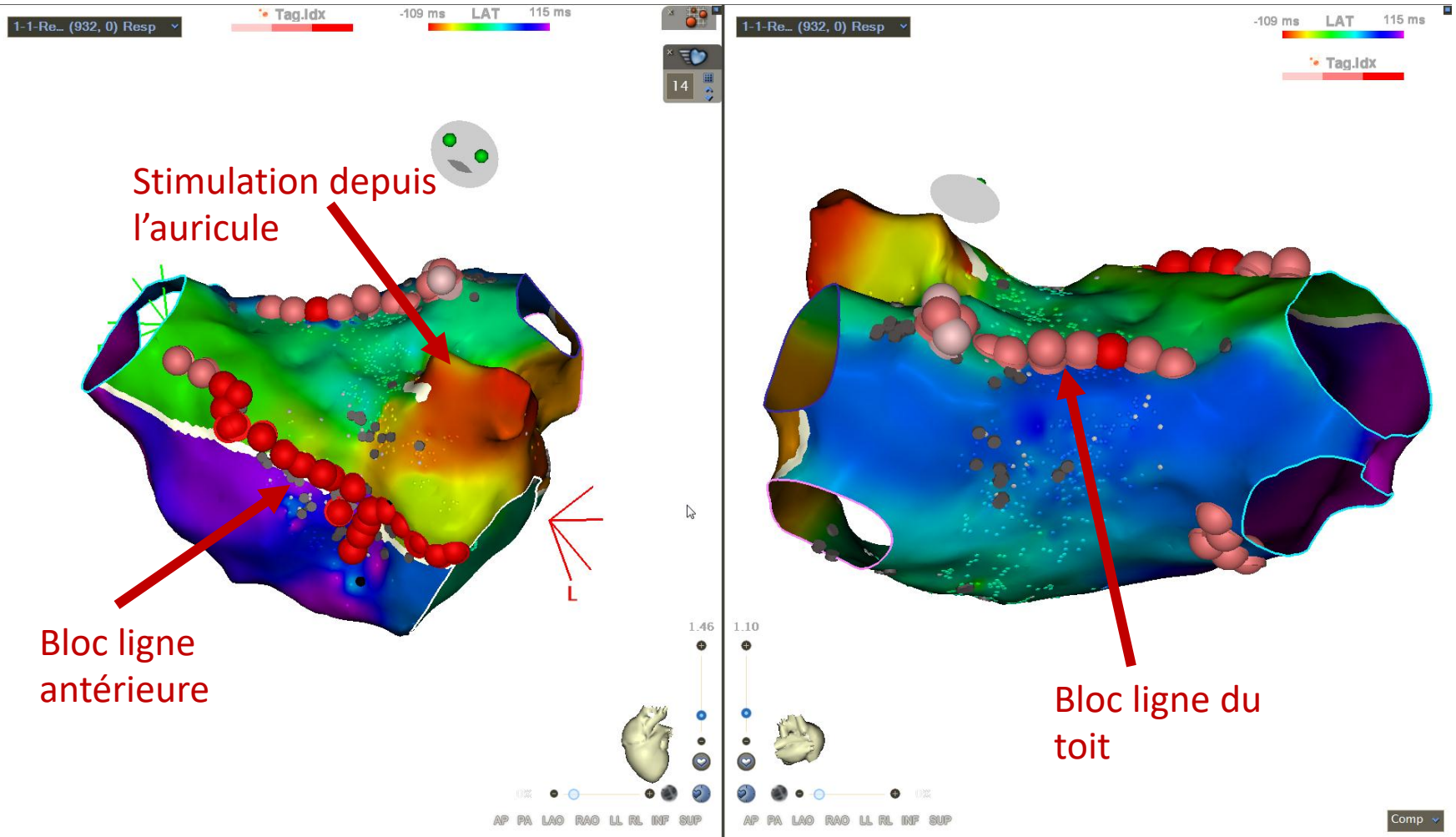

Complément VPID



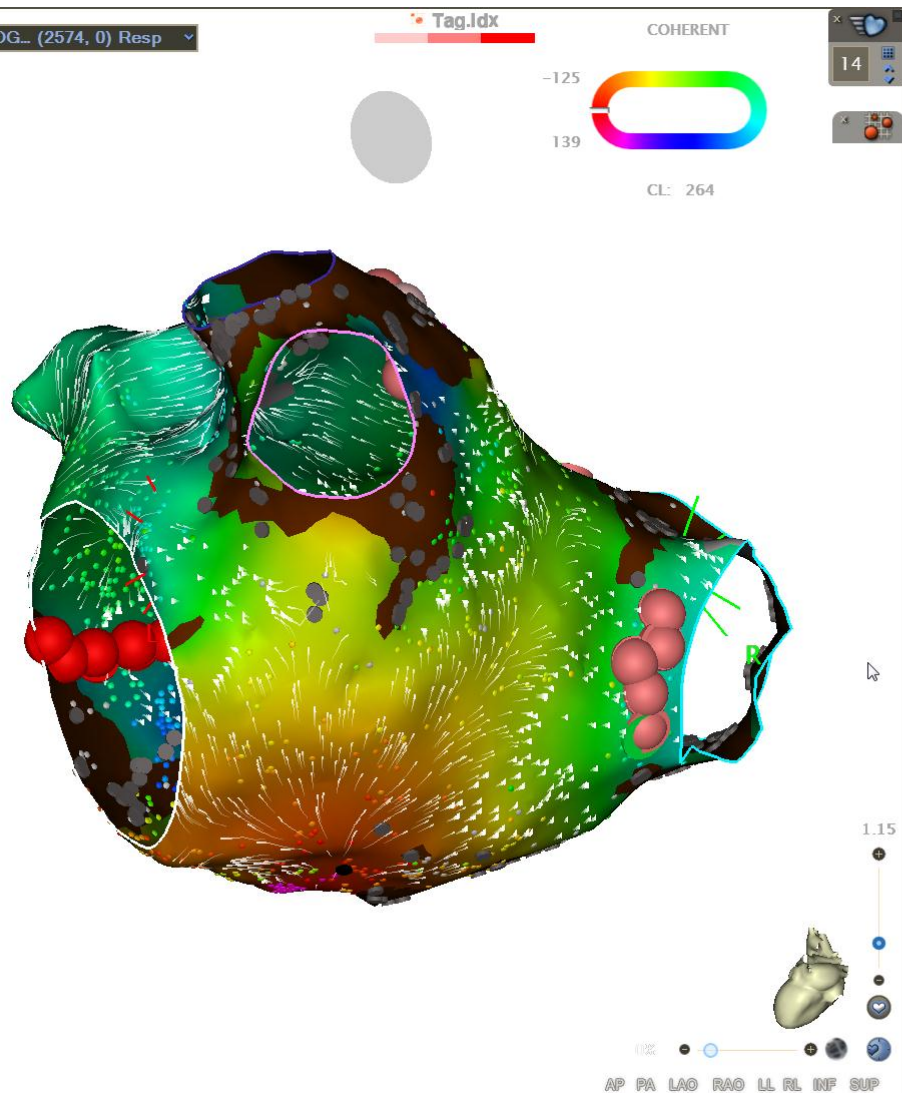

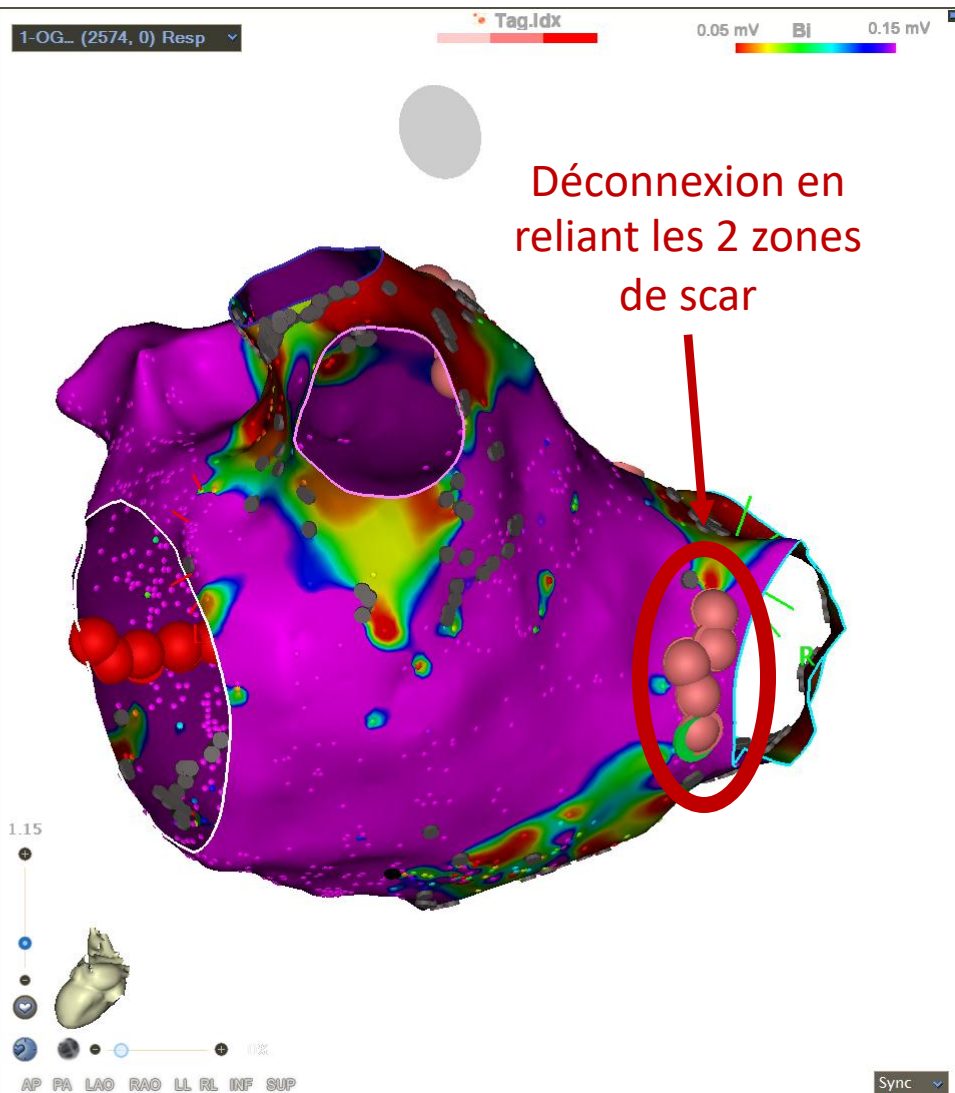

ECG FIN



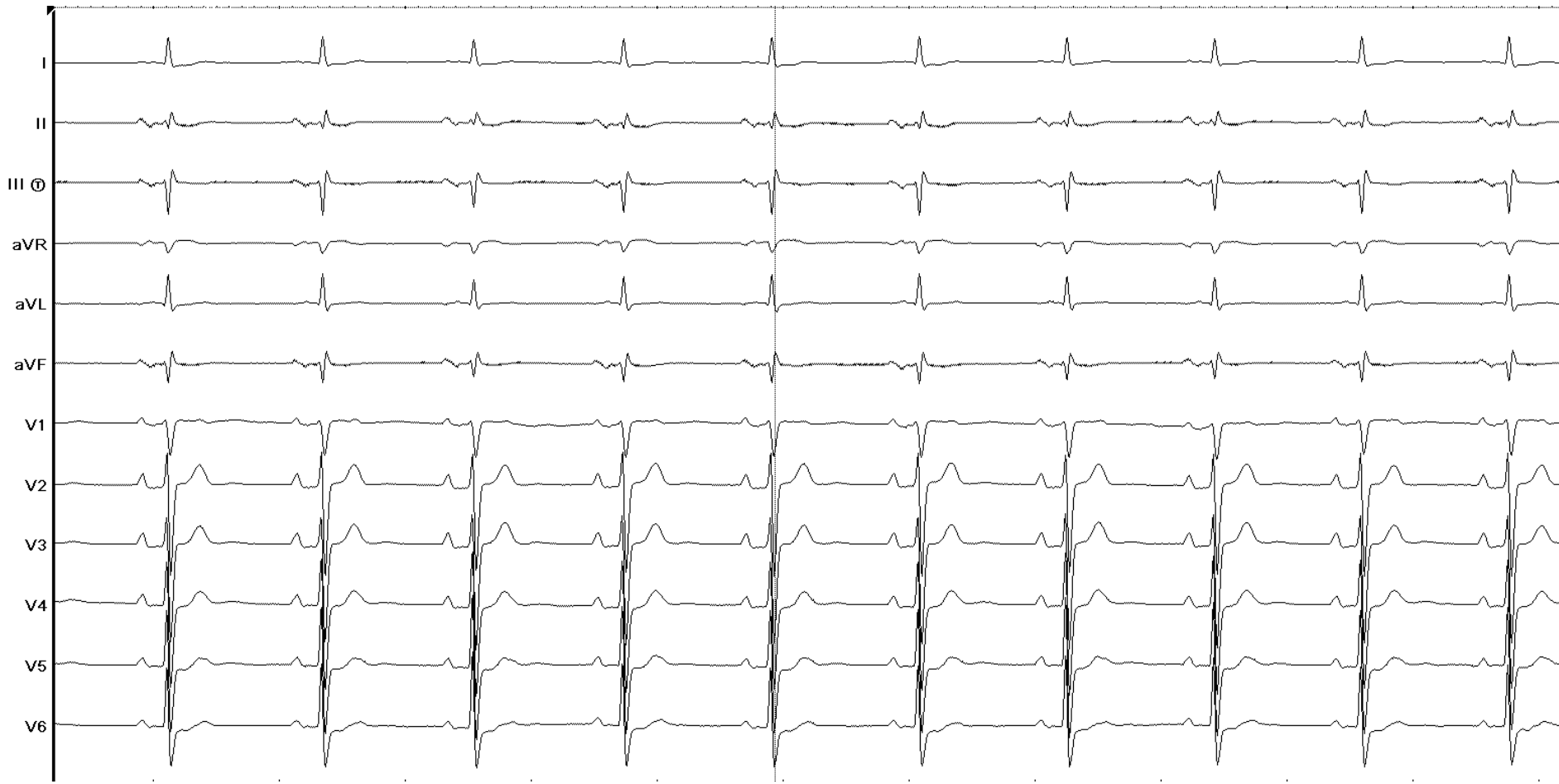

DONNEES POST- ABLATION

- 4 min de scopie ($779 \mu\text{Gym}^2$)
- 8 min de RF
- 22kJ d'énergie RF